

FIG. 1

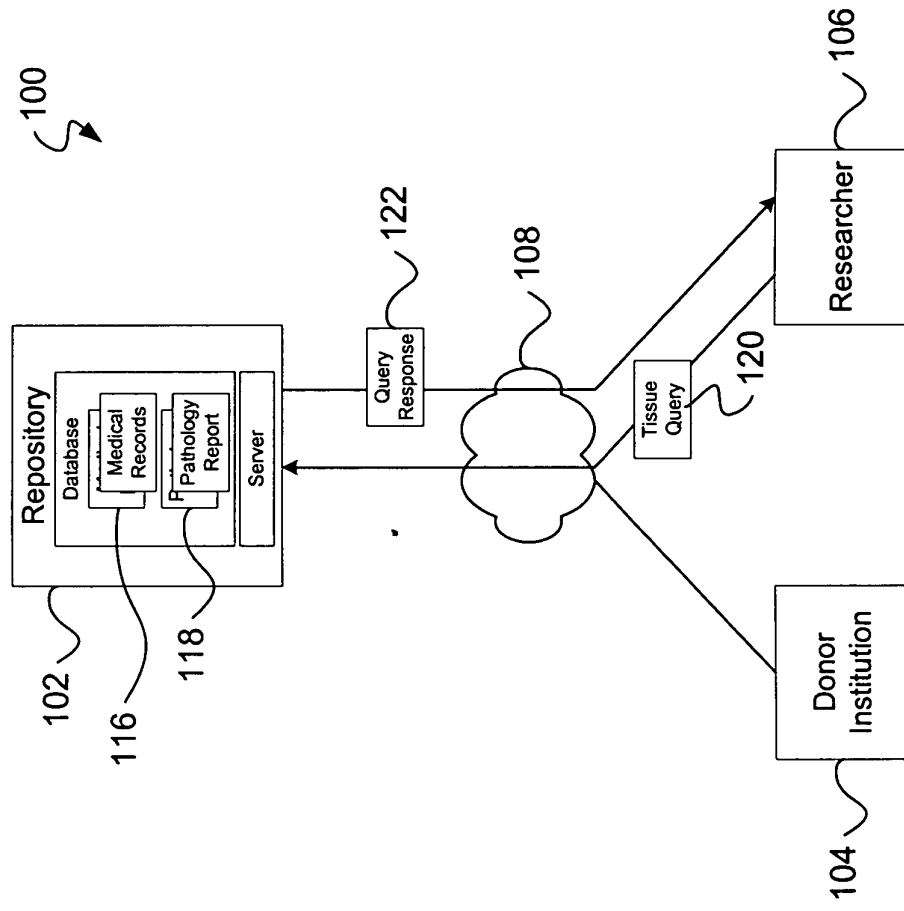

FIG. 2

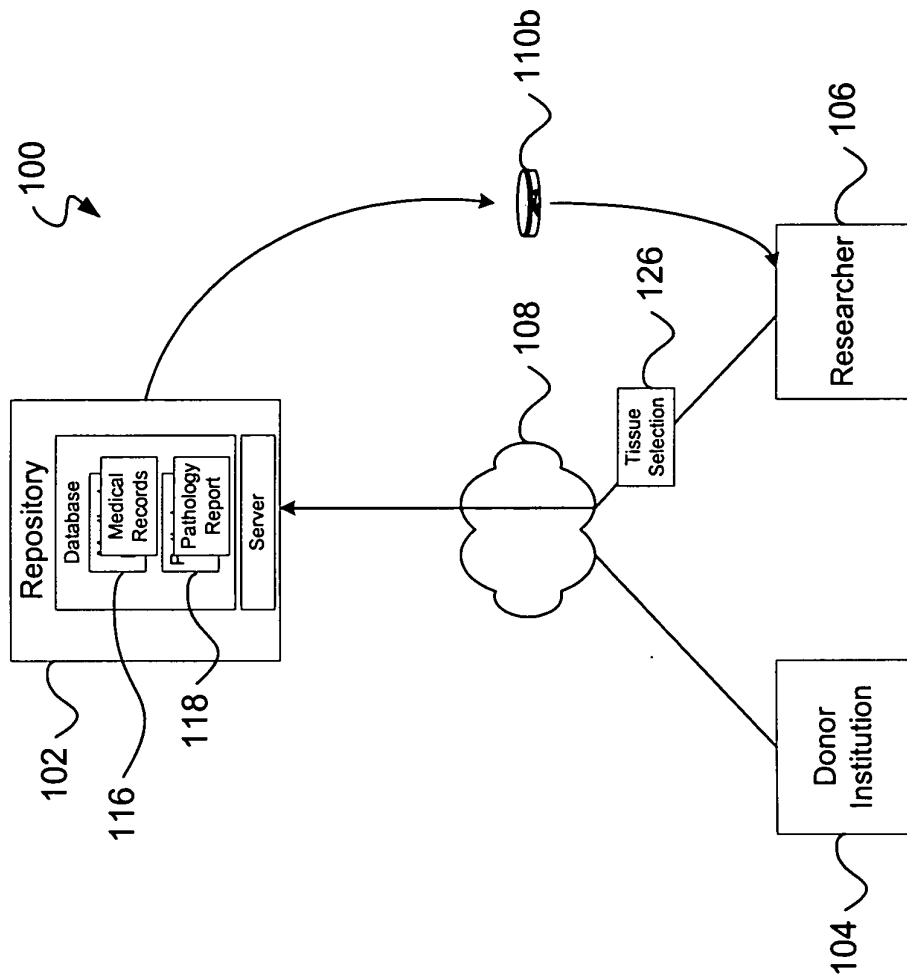

FIG. 3

Diagnosis:

Neoplasm
Non-neoplasm
Other disease
No pathology

Breast
Cardiovascular
Digestive

Adenocarcinoma of the Breast, Metastatic
Adenocarcinoma of the Breast, Benign

Format:

All ☐

Frozen ☒

Paraffin ☐

Appearance: All ☒

Diseased ☐

Normal ☐

Mixed ☐

Run Query

FIG. 5

10053082-10201-23025001

Ardaas ID: A10000008998		DDC Data Entry - Microsoft Internet Explorer	
<div>Ardaas Donor</div> <div>Specimen Pathology</div>			
Case ID	C10000008998		
Pathology Report Date	09 - 2001		
Procedure	Gastrectomy, sub	<u>Adenocarcinoma of stomach</u> <u>Adenocarcinoma of stomach, intestinal type</u> <u>Adenocarcinoma of stomach, metastatic</u> <u>Adenocarcinoma of stomach, signet ring cell type</u> <u>Adenocarcinoma, metastatic, consistent with colon primary</u> <u>Adenocarcinoma, metastatic, consistent with rectal primary</u> <u>Adenocarcinoma, metastatic, consistent with gastric primary</u> <u>Adenoma of cecum</u> <u>Adenoma of cecum, tubulovillous</u> <u>Adenoma of colon</u> <u>Adenoma of colon, tubular</u> <u>Adenoma of colon, villous</u> <u>Adenoma of liver</u> <u>Adenoma of pancreas, microcystic</u> <u>Adenoma of parotid gland, pleomorphic, cellular</u>	
Other Procedure	N/A		
Pathology Diagnosis	Select Diagnosis		
Other Diagnosis	N/A		
Tissue	Select Tissue		
Other Tissue	N/A		
Tissue Size (cm x cm x cm)	<input type="text"/> x <input type="text"/> x <input type="text"/> Not Specified <input type="checkbox"/>		
Tissue Weight (gm)	<input type="text"/> Not Specified <input type="checkbox"/>		
Histological Type	Select Type <input type="button" value="v"/>		
Histological Nuclear Grade	Select Grade <input type="button" value="v"/>		

FIG. 6

FIG. 7

170

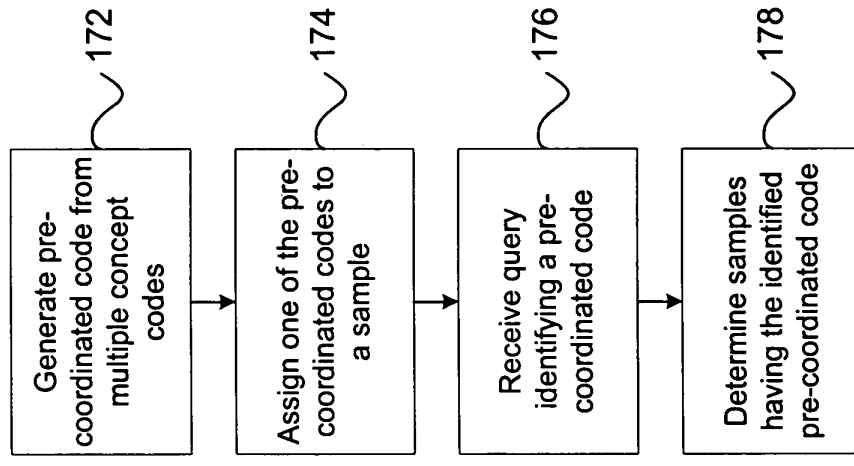

FIG. 7